

37yo FM bilateral HSV one mo after Moderna Vaccine

- Rx: Zirgan Tobradex OU
- Acyclovir

March 2021

37yo F bilateral HSV 1 mo after Moderna Vaccine

Not improving in either eye

37yo FM bilateral HSV 1 mo after Moderna Vaccine
OS Zirgan, Tobradex, Besivance, Acyclovir



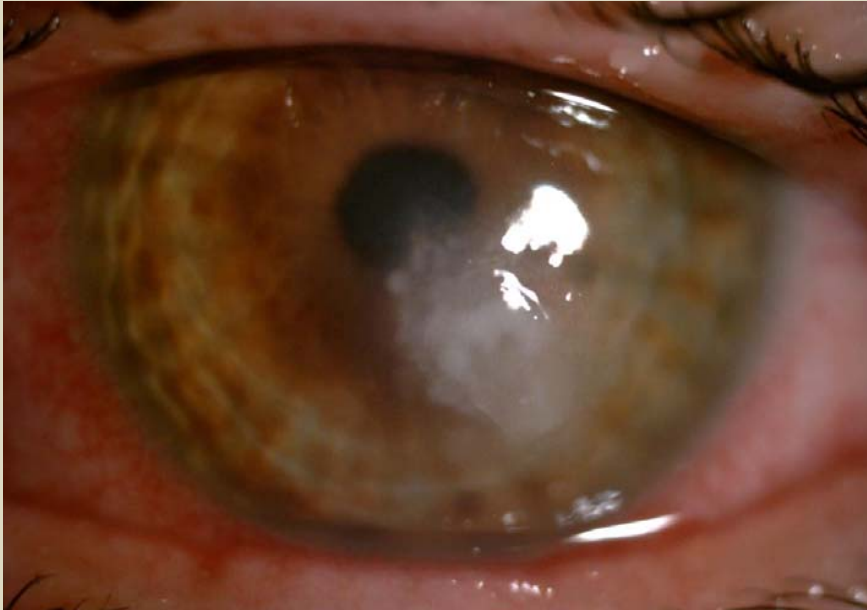

OS: 37yo FM bilateral HSV 1 mo after Moderna Vaccine
add Fortified Vancomycin, Tobradex



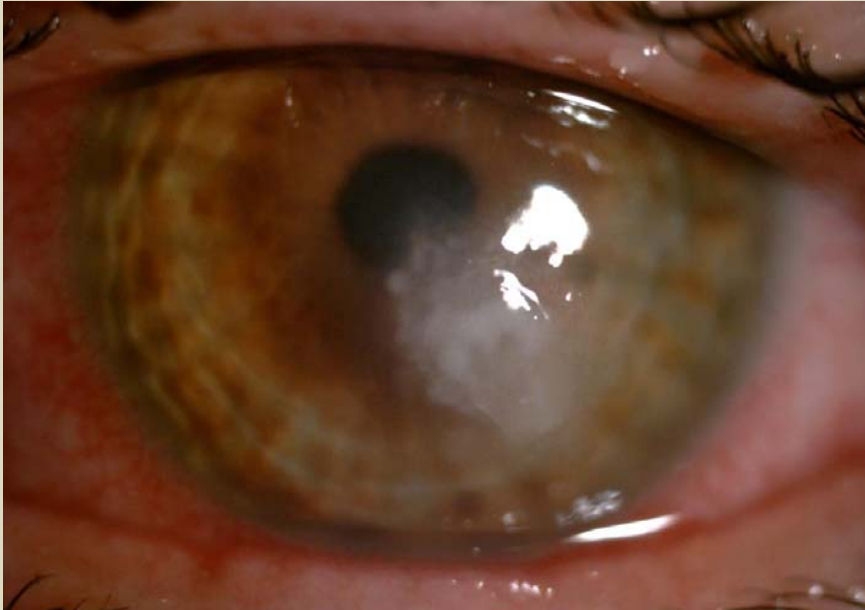

Day 5



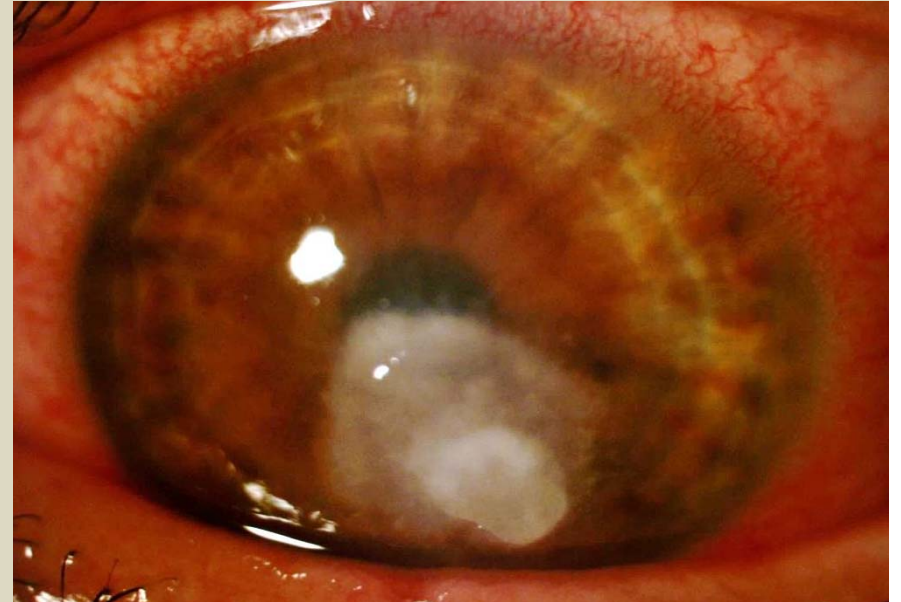

OS: 37yo FM bilateral HSV 1 mo after Moderna Vaccine
C&S add Natamycin Fortified Vancomycin, Tobradex



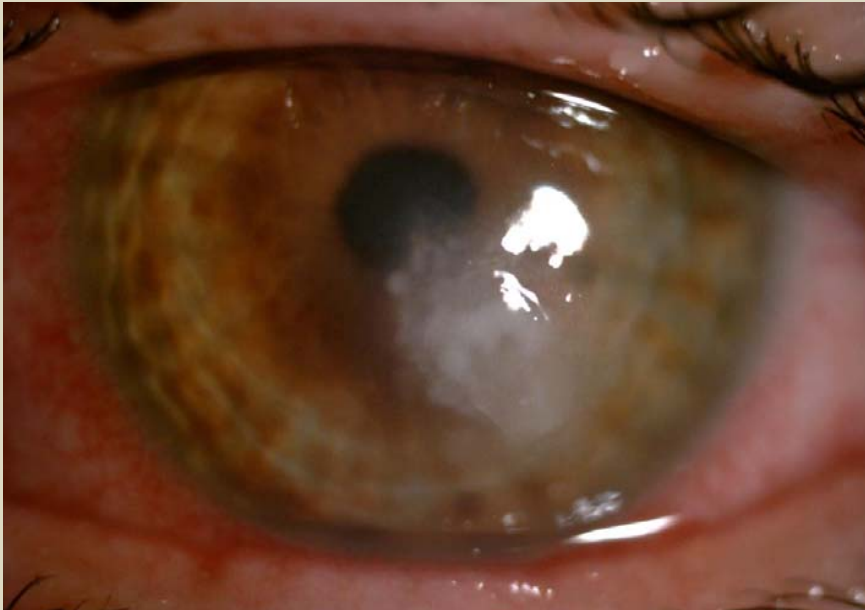

Day 5

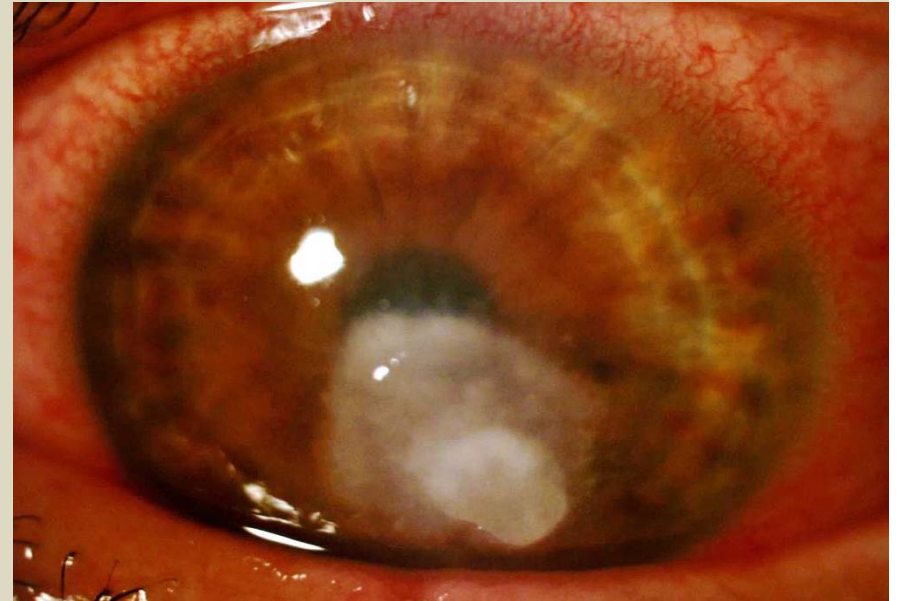

Day 13

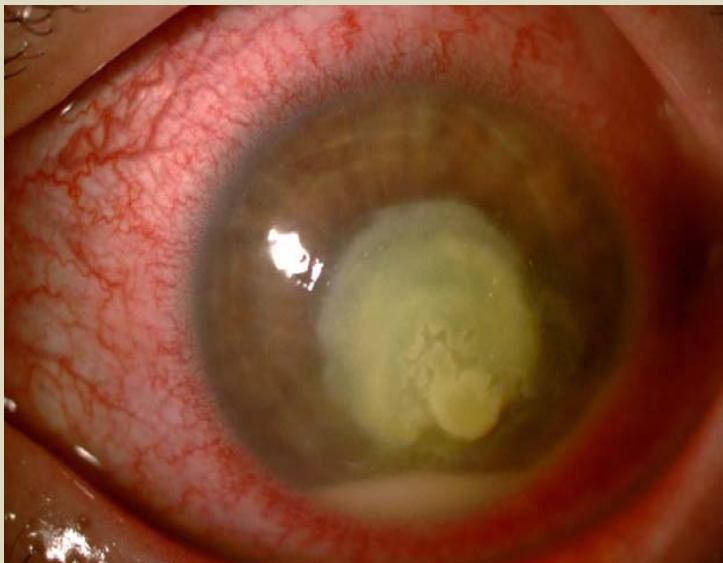

Richard Erdey, MD

OS: 37yo FM bilateral HSV 1 mo after Moderna Vaccine
Voriconazole Injections, Natamycin Fort abs



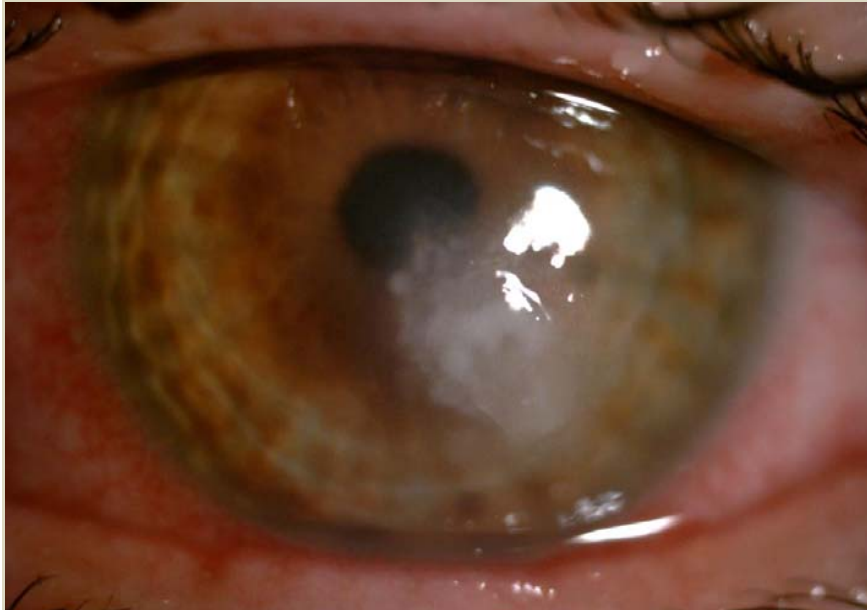

Day 5



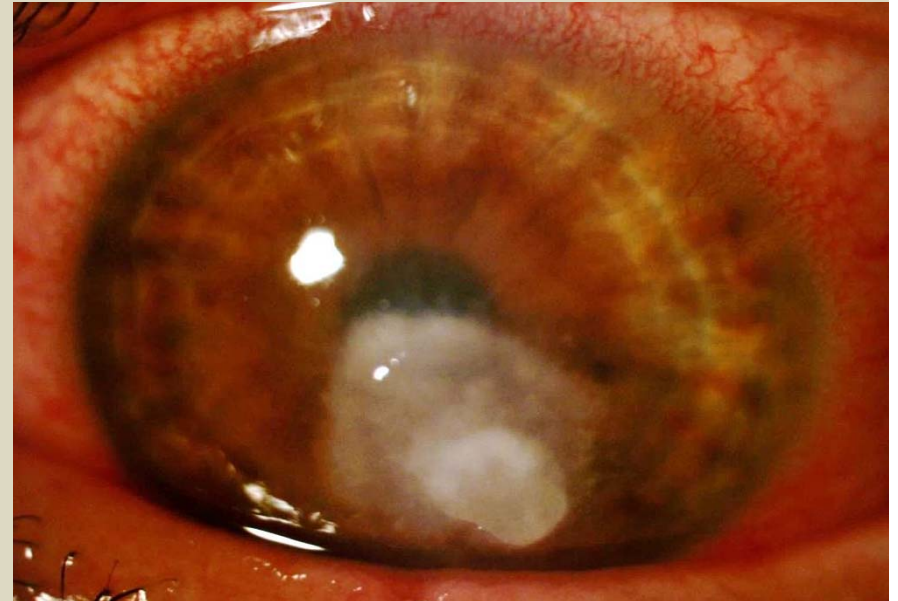

Day 13



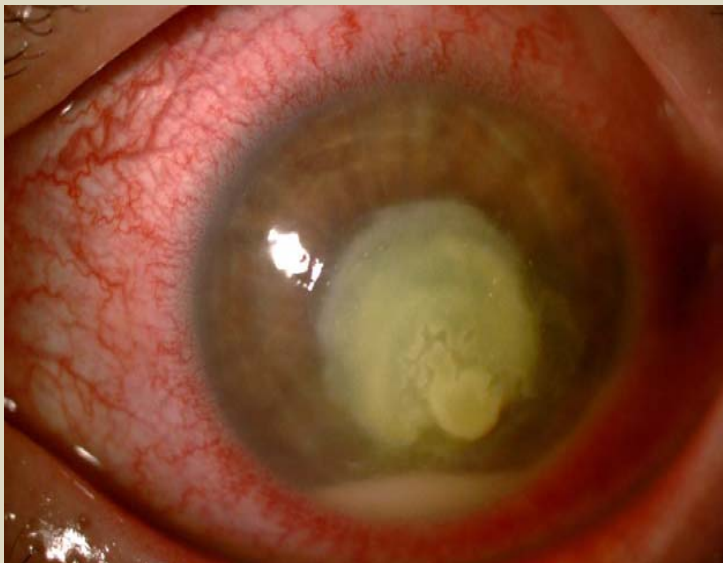

Day 20



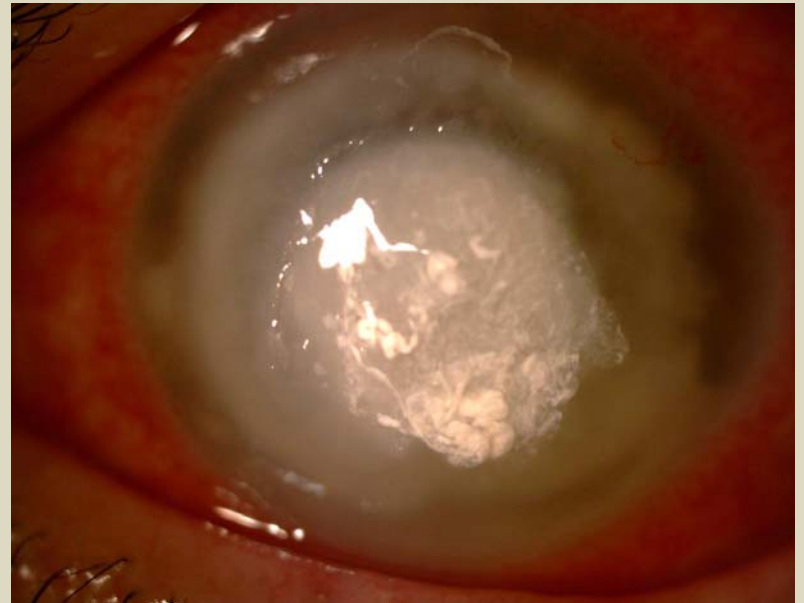

OD: 37yo FM bilateral HSV 1 mo after Moderna Vaccine



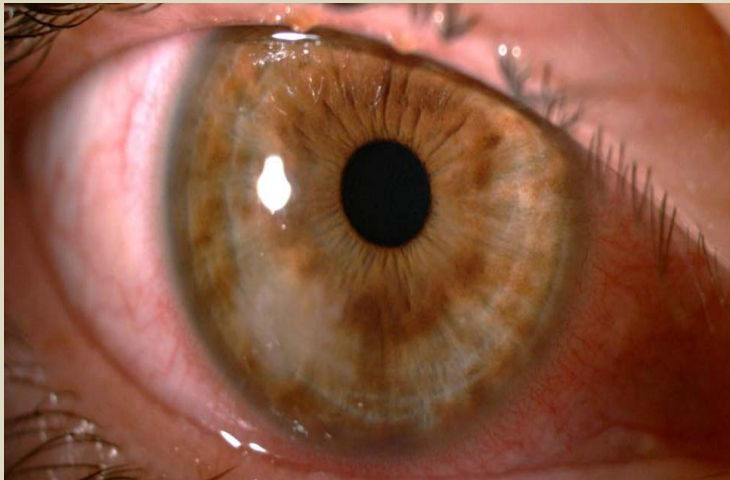

OD: 37yo FM bilateral HSV 1 mo after Moderna Vaccine



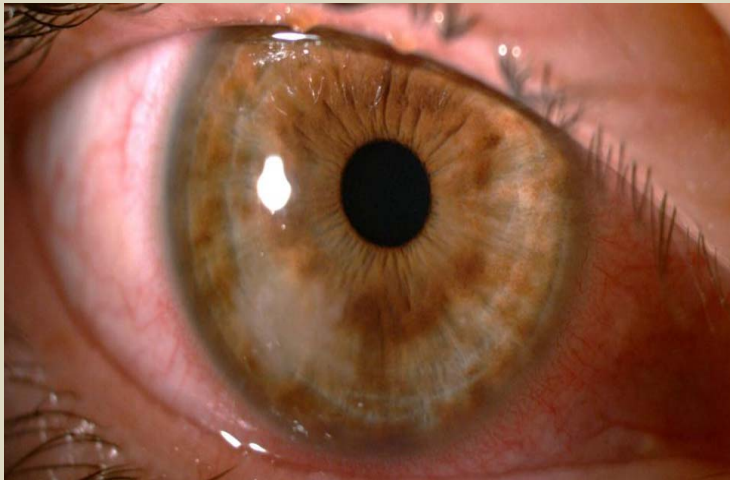

Day 5



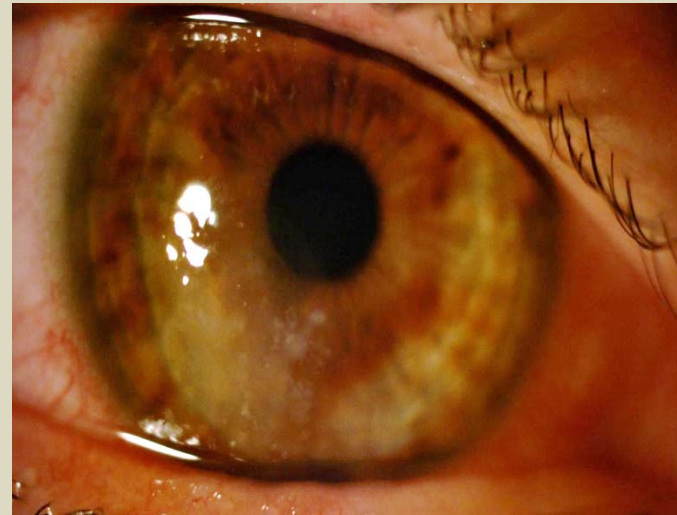

OD: 37yo FM bilateral HSV 1 mo after Moderna Vaccine
Natamycin Fortified abs



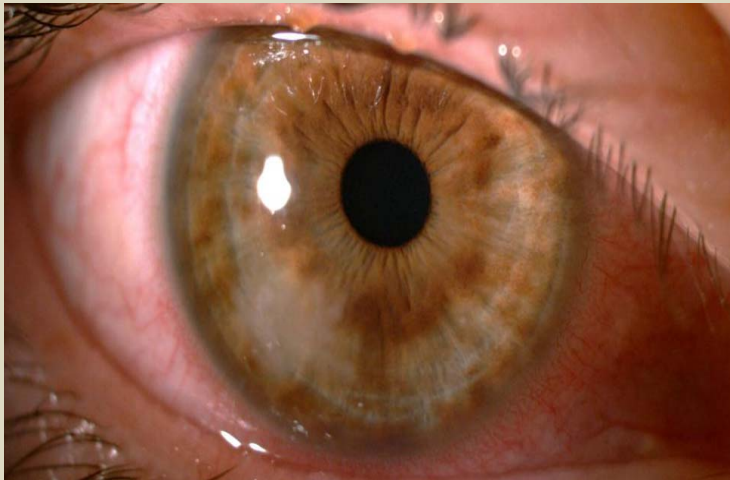

Day 5

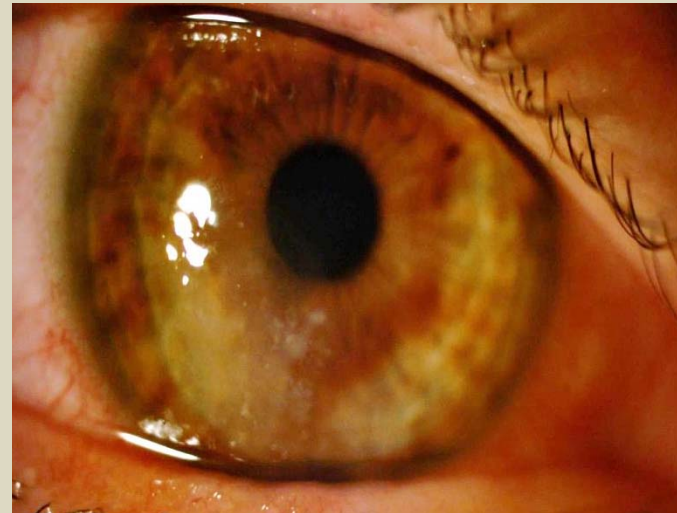

Day 13

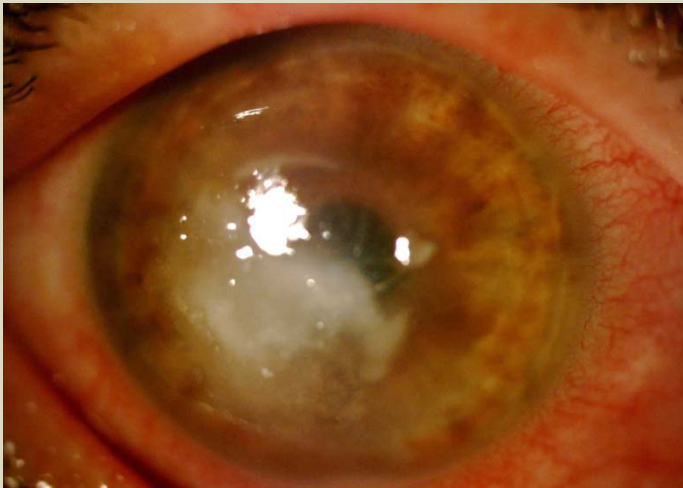

Richard Erdey, MD

37yo FM bilateral HSV 1 mo after Moderna Vaccine
OD Voriconazole Injections, Natamycin Fort abs



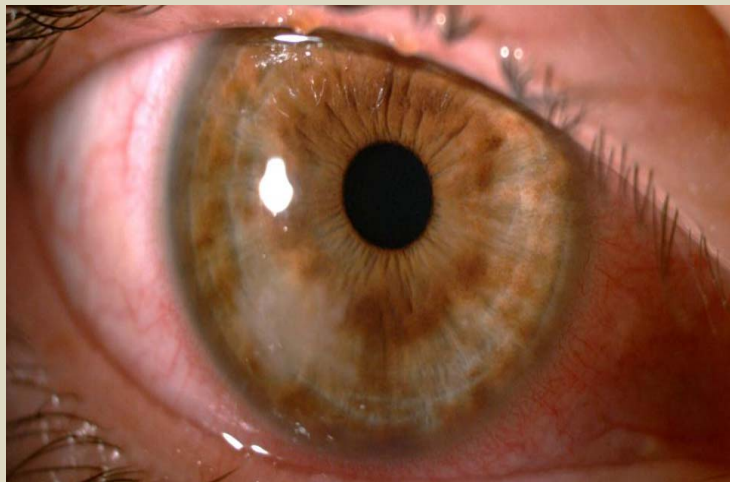

Day 5



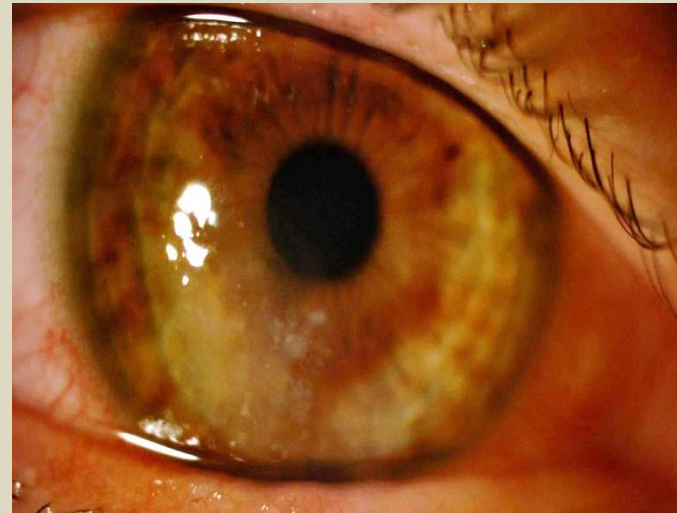

Day 13



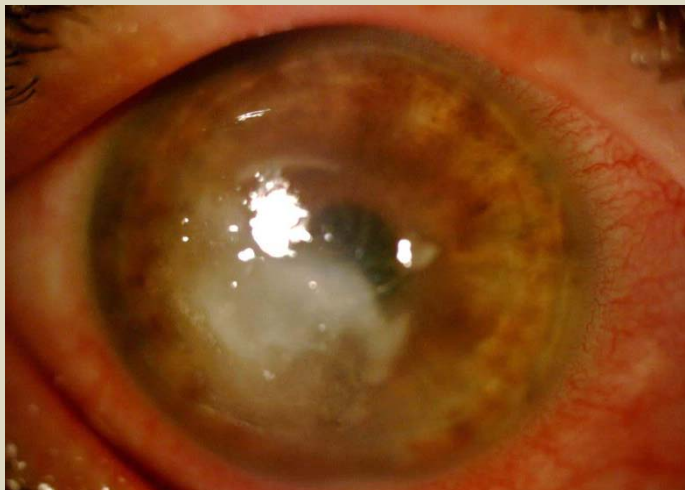

Day 20



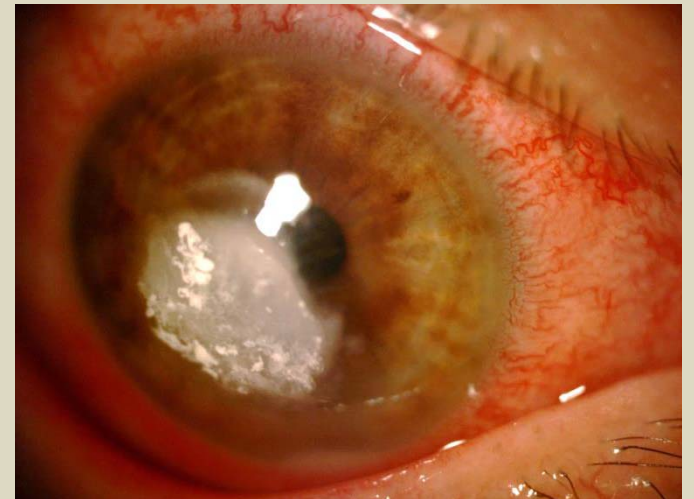

Topical Natamycin, Intracameral, corneal voriconazol



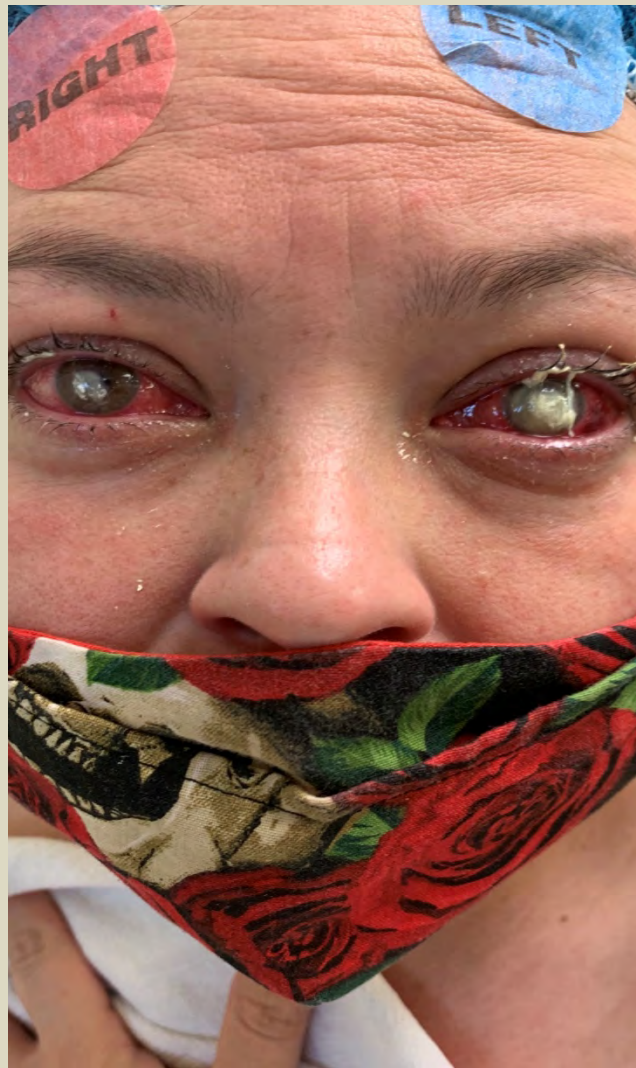

Richard Erdey, MD

Blood sugar?
Refer to OSU?
PANDEMIC?

OD: Day 22 Therapeutic DALK 10.0mm

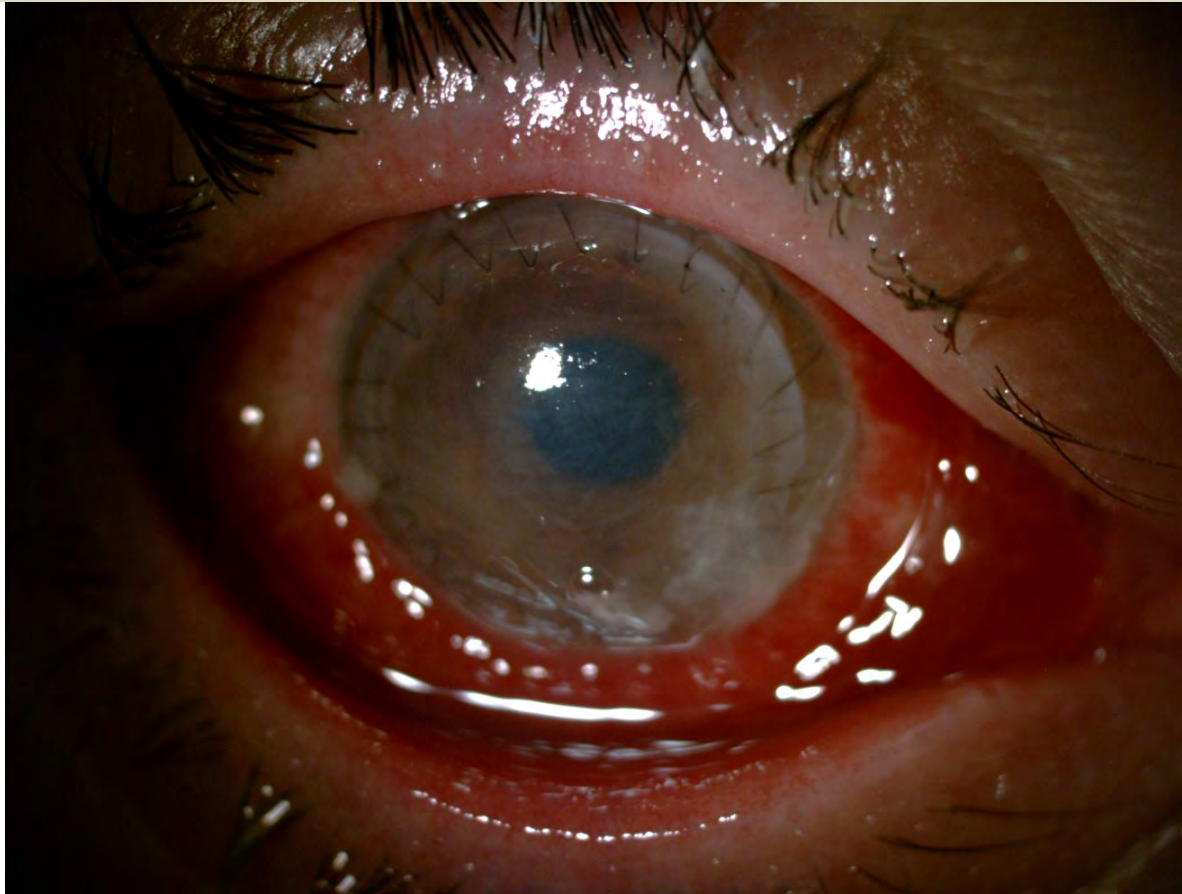

OS: Day 23 next day: Therapeutic PKP

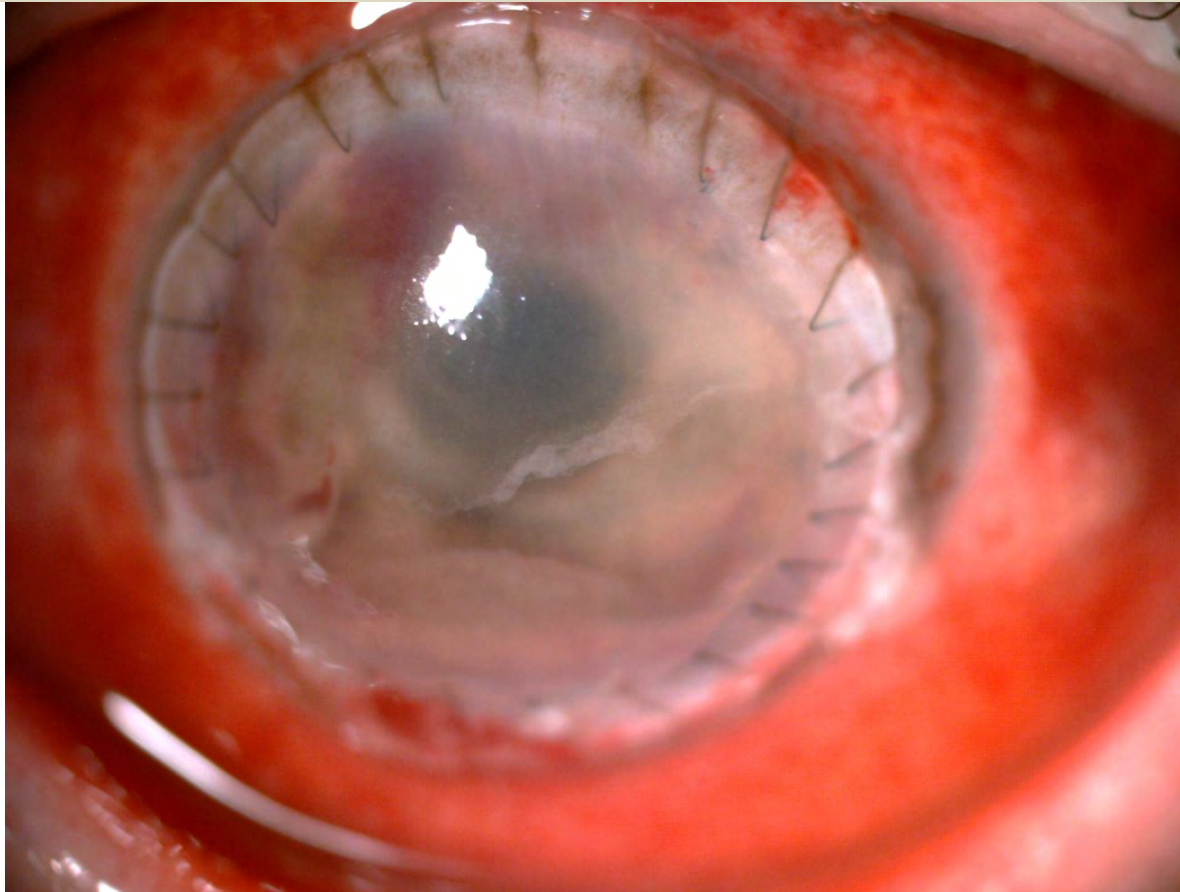

Fusarium

- Confocal image



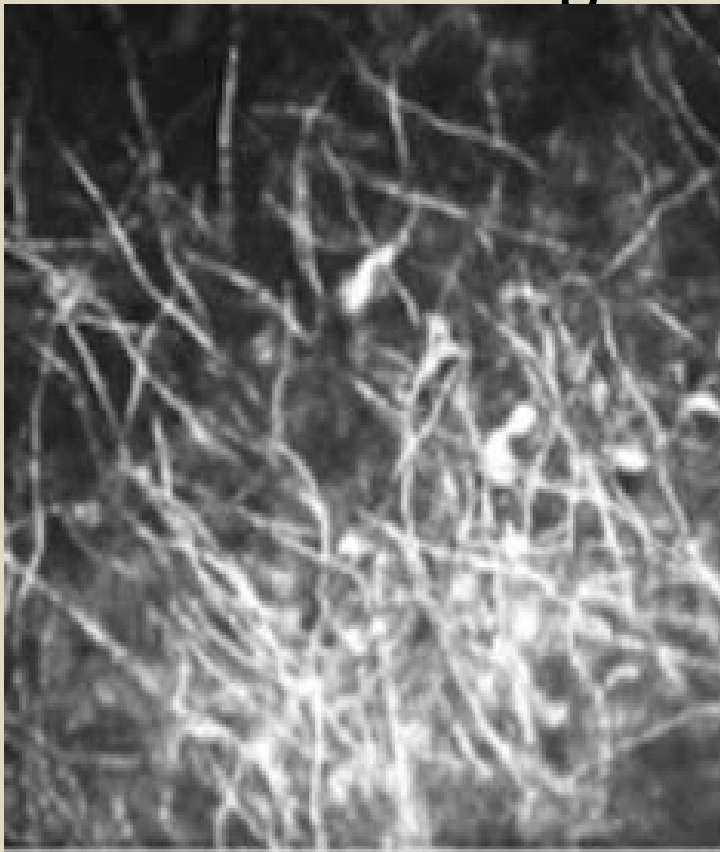

culture/slide



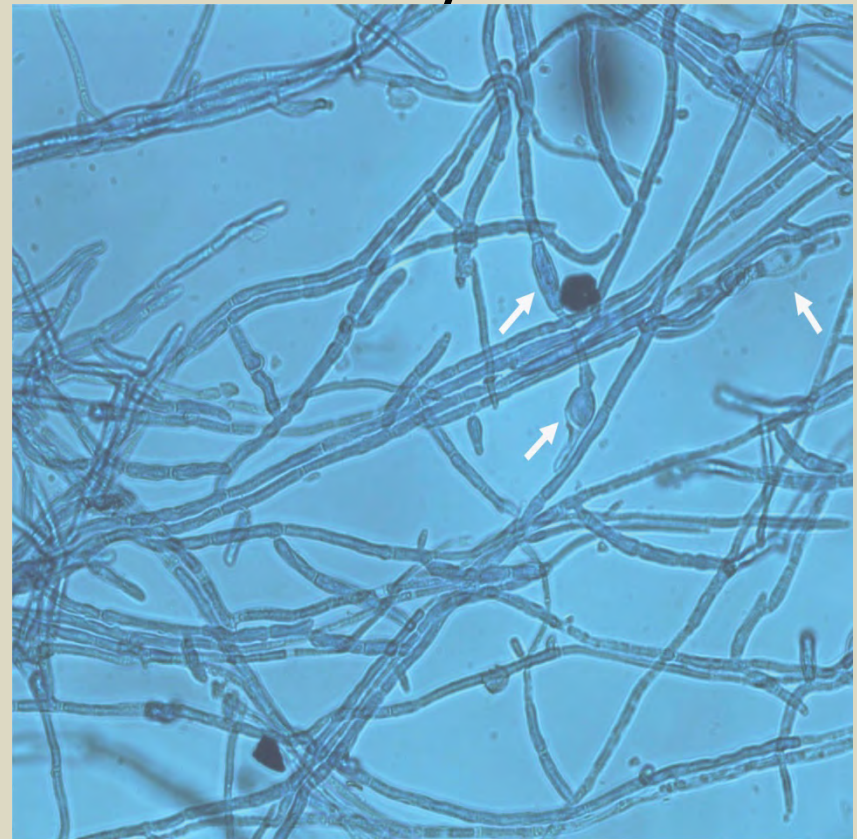

OD: 2nd DALK, cataract ext w IOL, Molteno valve in vitreous
BSCVA OD 20/200 (glaucomatous optic neuropathy)



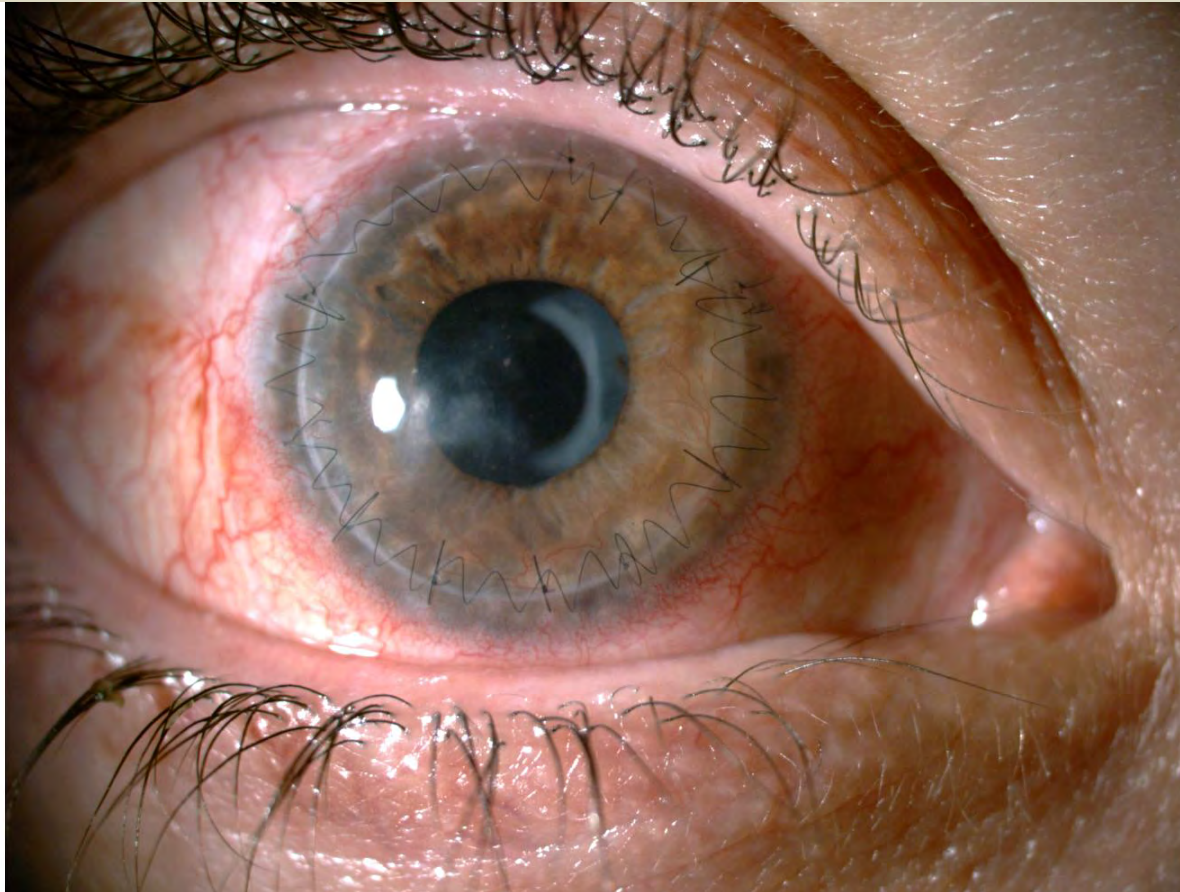

OS: result of 3rd therapeutic graft: failure
Iridocorneal adhesion 360 degrees

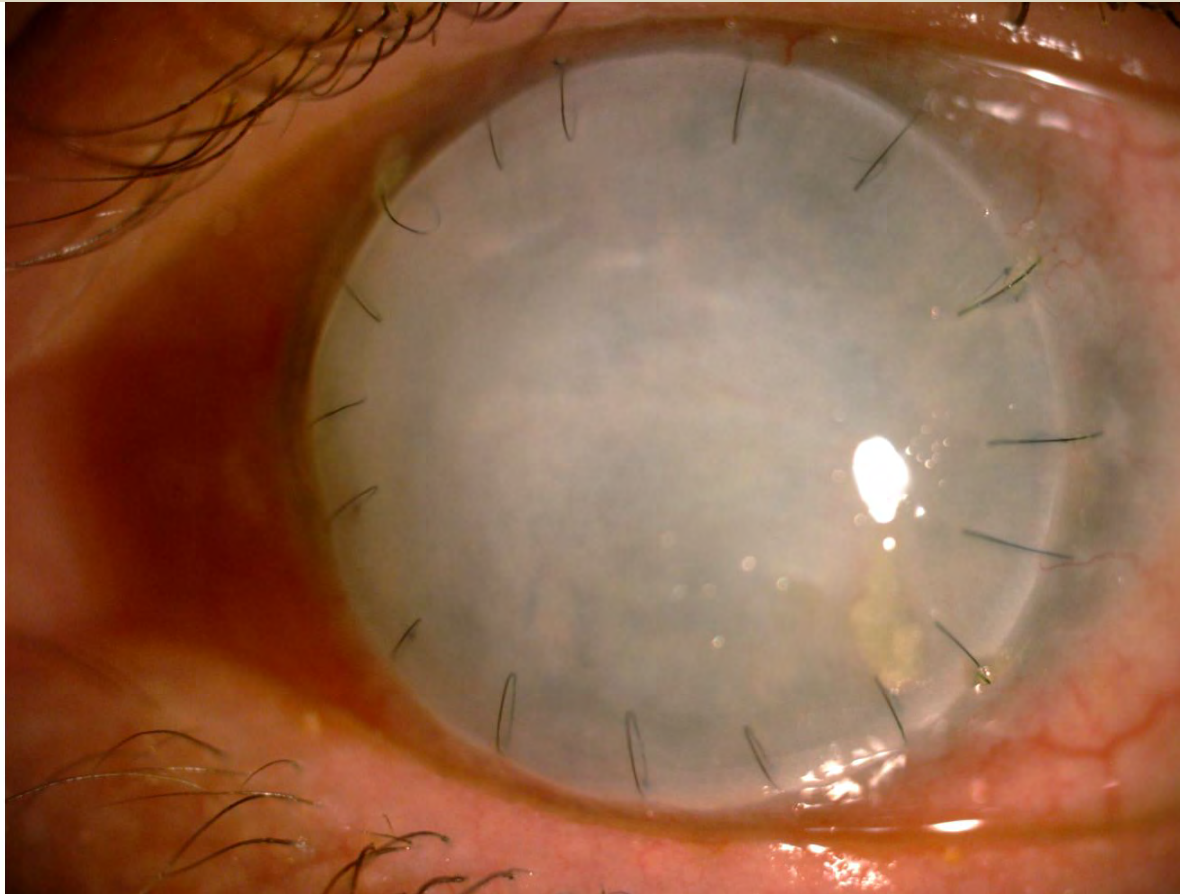

OS:

Result: 4th PK w synechialysis of complete iridocorneal
adhesion for 360 degrees, cataract extraction IOL

Best Corrected VA 20/20!

NO GLAUCOMA!



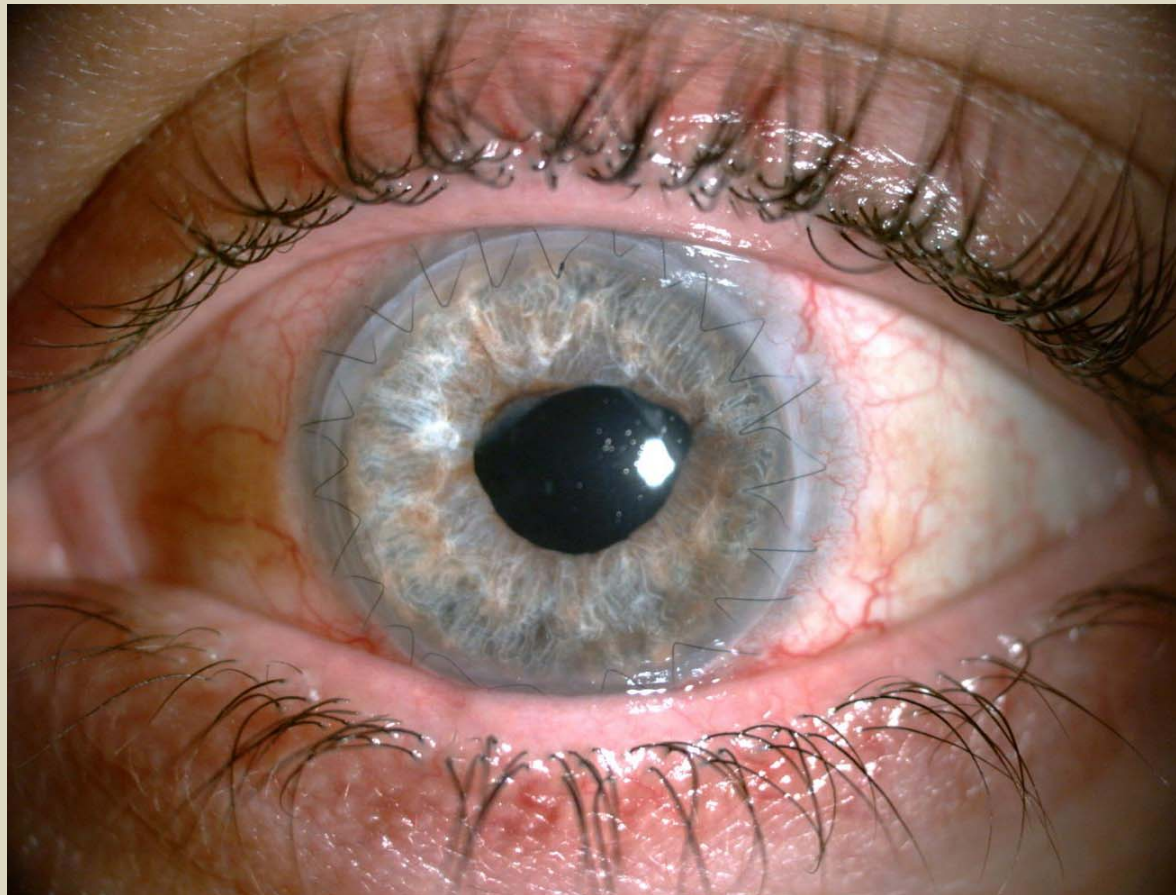

Richard Erdey, MD

Topography 8/2022: Regular astigmatism OU

OD: 2nd DALK 6/2021 suture out

OS: 4th PK 10/2021 suture in

L	08/01/2022 11:07		L			L	
R	08/01/2022 11:07	Comment	R		Diagnosis	R	



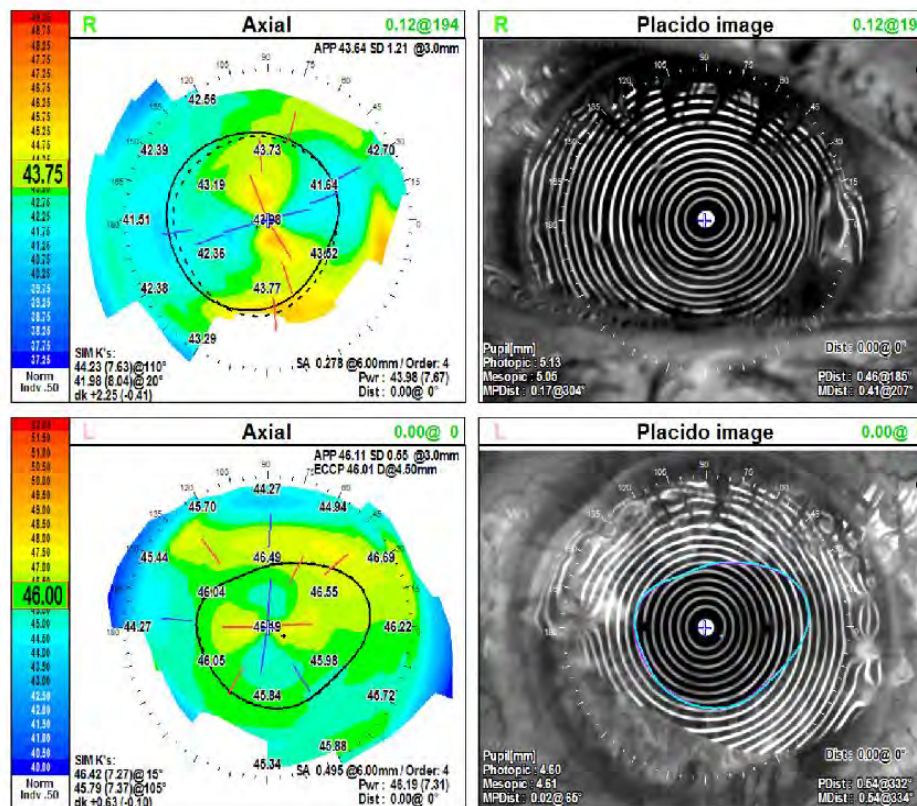

- OD: BSCVA 20/400 clear DALK cornea however vision is limited by glaucomatous optic neuropathy

- OS: BSCVA remains 20/20!



